# Original Article

# Comparative prospective clinical evaluation of computer aided design/ computer aided manufacturing milled BioHPP PEEK inlays and Zirconia inlays

Vijaya Kumar Rajamani, Sandeep Singh Reyal, Eraiah Mahesh Gowda, Muttige Parameshwara Shashidhar

Department of Dental Surgery and Oral Health Sciences, Division of Prosthodontics and Crown & Bridge, Armed Forces Medical College,

Pune, Maharashtra, India

# **Abstract**

Aim: The aim of the present study was to clinically assess the performance of BioHPP PEEK material when used for inlay restoration and to compare it with widely used zirconia inlays. This clinical study was undertaken to evaluate their performance in terms of retention, colour matching, marginal discoloration, marginal adaptation, secondary caries, surface texture, wear-anatomic form, postoperative sensitivity and fracture resistance using the modified Ryge's criteria.

Settings and Design: In vivo - prospective clinical study.

Material and Methods: A total of 40 patients were selected based on inclusion and exclusion criteria requiring inlays. The patients were further divided in two groups: Group A - Consisted of 20 permanent maxillary and mandibular carious posterior teeth restored with BioHPP PEEK inlays and Group B - Consisted of 20 permanent maxillary and mandibular carious posterior teeth restored with CAD/CAM zirconia inlays (sintered monolithic zirconia, Zolid, Amann Girrbach AG, Koblach, Austria). Two prosthodontists, who were blinded to the study groups, evaluated the restorations. In cases of widely different scores, the observers re-evaluated the restorations and reached a consensus. Restorations were evaluated at the end of 1 week (base line), 3 months, 6 months, and 12 months, using modified Ryge's criteria.

Statistical Analysis Used: Chi-square' test, 'Fisher's exact' test and 'z' test.

**Results:** 90% of the BioHPP PEEK inlays were rated satisfactory in comparison to 95% of zirconia inlays. Sensitivity score was 10% in BioHPP PEEK inlays and 15% in zirconia inlays. No significant difference was encountered with other parameters in this study.

**Conclusion:** The BioHPP PEEK when used as indirect aesthetic restorations was found to be satisfactory with relatively low rate of fracture over an observation period of one year in comparison to zirconia inlays in posterior teeth. The BioHPP PEEK can be a suitable alternative with high level of accuracy in terms of retention, marginal quality and aesthetics.

Keywords: BioHPP PEEK, inlay, modified Ryge's scale, zirconia

Address for correspondence: Dr. Sandeep Singh Reyal, Department of Dental Surgery and Oral Health Sciences, Division of Prosthodontics and Crown & Bridge, Armed Forces Medical College, Pune - 411 040, Maharashtra, India. E-mail: reyalsandeep1331@gmail.com

Submitted: 19-Apr-2021, Revised: 19-May-2021, Accepted: 22-Jun-2021, Published: 10-Aug-2021

Access this article online									
Quick Response Code:	Website:								
具然美国	www.j-ips.org								
	DOI: 10.4103/jips.jips_57_21								

This is an open access journal, and articles are distributed under the terms of the Creative Commons Attribution-NonCommercial-ShareAlike 4.0 License, which allows others to remix, tweak, and build upon the work non-commercially, as long as appropriate credit is given and the new creations are licensed under the identical terms.

For reprints contact: WKHLRPMedknow\_reprints@wolterskluwer.com

How to cite this article: Rajamani VK, Reyal SS, Gowda EM, Shashidhar MP. Comparative prospective clinical evaluation of computer aided design/computer aided manufacturing milled BioHPP PEEK inlays and Zirconia inlays. J Indian Prosthodont Soc 2021;21:240-8.

# **INTRODUCTION**

Tooth-coloured restorations for posterior teeth are gaining popularity among patients primarily due to aesthetic considerations, whereas clinicians are more concerned about the biological and functional requirements of restorative materials.[1] Longevity of the teeth is determined by remaining tooth structure and vital pulp, especially in cases, where a large amount of tooth tissue has been compromised due to abrasion or injury. [2-4] In cases of the fractured teeth and large caries in addition to traditional full coverage crowns simplified designs with inlays have been recommended.<sup>[5]</sup> Computer aided designing - Computer aided manufacturing (CAD-CAM) restorations have been proven to be strong and long lasting hence are being routinely used for a wide range of dental restorative indications such as inlays, onlays, laminate veneers, partial and all-ceramic crowns.[6]

Varieties of materials are being used for posterior teeth for inlay restorations ranging from resins to ceramics. CAD/CAM zirconia restorations are more popular because of its strength, fracture resistance, and biocompatibility.<sup>[7-9]</sup> Polyetherarylketone has shown promising results as dental restorative biomaterial. It is a thermoplastic high-performance polymer with a melting point of about 343°C. Biocompatible High-Performance Polymer (BioHPP) is a variant of polyetheretherketone (PEEK) developed by Bredent (Bredent, GmbH Senden, Germany) for dental applications. This has been modified by adding 20% ceramic filler with a grain size between 0.3 to 0.5 µm to resin matrix. The smaller filler particles have resulted in homogeneity of the restoration with good polishability.<sup>[10]</sup>

Even though zirconia is popular material for inlay restorations, it carries the disadvantage of abrasion of the opposing enamel by virtue of its hardness, which is clinically significant over a period of time.<sup>[11]</sup> BioHPP PEEK inlays are comparatively resilient and don't abrade opposing natural teeth.[12] Over the recent years, lot of research has been done in evaluating the clinical performance of zirconia as biomaterial including their role as inlay material. BioHPP PEEK is a relatively new material and its performance is sparsely reported in the literature. This study was undertaken to clinically assess the performance of BioHPP PEEK inlays and to compare it with popularly used zirconia inlays. Clinical features like retention, colour matching, marginal discoloration, marginal adaptation, secondary caries, surface texture, wear-anatomic form, postoperative sensitivity and fracture resistance were evaluated in this study using the modified Ryge's criteria.[13,14]

# MATERIALS AND METHODS

This study was conducted on forty patients requiring inlay restoration (on vital tooth) in the posterior segment. List of the patients requiring inlay restorations was prepared and they were serially numbered. All even numbered patients were taken up for zirconia inlays and odd numbered patients were taken up for BioHPP PEEK inlays. The patients with permanent maxillary and mandibular posteriors with dentinal caries, available for the entire period of observation and with sound periodontium and class I occlusion patients with full complement of minimal 28 teeth excluding third molars were included in the study. Patients with large pulp chamber, necrotic pulp, poor oral hygiene, requiring pulp therapy and those with heavy occlusal forces/TMJ disorders were excluded from the study.

Consent from the patients and ethical clearance from the institutional ethical committee (IEC/AFMC/Dental Surgery/DL08/18-19) was obtained. Prerestorative oral prophylaxis was undertaken in all the required cases. Diagnostic casts were made and radiographs were taken to analyse the contour, position and height of tooth. Inlay preparation was done following all the principles of inlay tooth preparation with tungsten carbide burs (SKU: 18049, SS White Inlay/Onlay kit). [2] On completion of inlay tooth preparation, calcium hydroxide cavity liner (Dycal, Dentsply) was placed over the prepared pulpal floor. Final impressions were made using elastomeric impression materials with two-stage putty wash technique. The prepared tooth was restored with eugenol-free provisional restorative material.

The internal fits of restorations were evaluated. The intaglio surface of zirconia inlay was sandblasted to enhance surface roughness and BioHPP PEEK inlay was etched with 10% hydrofluoric acid for 3 minutes, followed by rinsing and drying. Etched inlay surfaces were treated with a silane coupling agent (Scotch bond, BioHPP PEEK primer, 3M ESPE, USA) for 5 min. Tooth surface were etched and applied with dentine bonding agent as per the manufacturer's instructions. All the inlays were luted adhesively with resin cement (Relyx U200 resin cement, 3M ESPE USA); occlusion was evaluated and adjusted as necessary.

Two prosthodontists evaluated both the restorations, who were blinded to the study groups. In cases of different scores, the observers re-evaluated the restorations and reached a consensus [Figures 1 and 2]. The patient was re-evaluated by the same prosthodontists at intervals of 3 months and 6 months and 1 year [Figures 3-7]. At the recall intervals, the restorations were evaluated using modified United States Public Health Service/Ryge's criteria [Table 1]

# Table 1: Modified Ryge's criteria

Dislodgement/cementation failure

- I-Intact inlay-restoration is present with no fractures, cracks or chipping
- II-Displacement/mobility-damaged marginal quality of contacts leading to bulk fracture with or without partial loss of restoration (less than half of restoration)
- III-Complete decementation/loss of crown by patient-partial or complete loss of restoration or bulk fracture

#### Anatomical contour

- I<10% loss-the restoration is a continuation of existing anatomic form or is slightly flattened. It may be over contoured. When the side of the explorer is placed tangentially across the restoration, it does not touch two opposing cavosurface line angles at the same time
- II-50%-90% still remaining. A surface concavity is evident. When the side of the explorer is placed tangentially across the restoration, it does not touch two opposing cavosurface line angles at the same time, but the dentin or base is not exposed
- III-<50% still remaining. There is a loss of restorative substance such that a surface concavity is evident and the base and/or dentin are exposed Marginal integrity (visual inspection and explorer)
- I-None-the explorer does not catch when drawn across the surface of the restoration toward the tooth, or, if the explorer does not catch, there is no visible crevice along the periphery of the restoration
- II-Mild-the explorer catches and there is visible evidence of a crevice, which the explorer penetrates, indicating that the edge of the restoration does not adapt closely to the tooth structure. The dentin and/or the base is not exposed, and the restoration is not mobile
- III-Moderate-the explorer penetrates crevice defect extended to the dento-enamel junction

#### Cavosurface marginal discoloration

- I-No staining-there is no visual evidence of marginal discoloration different from the colour of the restorative material and from the colour of the adjacent tooth structure
- II-Slight staining-there is visual evidence of marginal discoloration at the junction of the tooth structure and the restoration, but the discoloration has not penetrated along the restoration in a pulpal direction
- III-Moderate staining-there is visual evidence of marginal discoloration at the junction of the tooth structure and the restoration that has penetrated along the restoration in a pulpal direction

#### Colour match

- I-The restoration appears to match the shade and translucency of adjacent tooth tissues
- II-The restoration does not match the shade and translucency of adjacent tooth tissues, but the mismatch is within the normal range of tooth shades
- III-The restoration does not match the shade and translucency of the adjacent tooth structure, and the mismatch is outside the normal range of tooth shades and translucency

# Surface texture

- I-Smooth-surface texture similar to polished enamel as determined by means of a sharp explorer
- II-Rough-surface texture gritty or similar to a surface subjects to a white stone or similar to a composite containing supramicron-sized particles III-Coarse-surface pitting is sufficiently coarse to inhibit the continuous movement of an explorer across the surface
- Secondary caries (visual inspection)
- I-The restoration is a continuation of existing anatomic form adjacent to the restoration
- II-There is visual evidence of dark discoloration adjacent to the restoration (but not directly associated with cavosurface margins)

## **Table 2: Periodontal status**

# Periodontal index, Russel, 1956 Score criteria

Negative: There is neither overt inflammation in the investing tissues nor loss of function due to destruction of supporting tissue

Mild gingivitis: There is an overt area of inflammation in the free gingiva which does not circumscribe the tooth

Gingivitis: Inflammation completely circumscribes the tooth, but there is no apparent break in the epithelial attachment

Gingivitis with pocket formation: The epithelial attachment has been broken and there is a pocket (not merely a deepened gingival crevice due to swelling in the free gingiva). There is no interference with normal masticatory function, the tooth is firm in its socket, and has not drifted Advanced destruction with loss of masticatory function: The tooth may be loose; may have drifted; may sound dull on percussion with a metallic instrument; may be depressible in its socket

and periodontal status (Periodontal Index, Russel, 1956) [Table 2]. SPSS (Statistical package for social sciences (IBM Corp. Released 2019. IBM SPSS Statistics for Windows, Version 26.0. Armonk, NY: IBM Corp.) was used to analyse data. Data was summarised and presented as numbers and percentages. 'Chi- square test', 'fisher's exact test' and 'z test' were used to compare the difference between the two groups where applicable. *P* < 0.05 was considered significant.

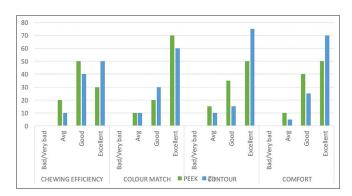

Figure 1: Comparison of chewing efficiency, color match, contour, and comfort

# **RESULTS**

A total of 40 teeth were selected and divided into two groups. 20 were restored with BioHPP PEEK inlays and remaining with zirconia inlays in the other 20 teeth. Over a period of 1 year, none of the participants dropped out at the follow-up observational period. As no fracture or dislodgement of the restorations was reported during the entire observational period, the

survival rate was assumed to be 100% for both groups. A satisfactory rating for inlay survival can be given to both the type of indirect aesthetic restorations as per modified Ryge's criteria.

In terms of anatomic contour, at the end of 03 months, 5% of BioHPP PEEK inlays had more than 10% slight flattening and in zirconia inlays 100% of cases had no change in contour i.e., <10% flattening (P = 0.31). At the end of 1 year, slight change in one case did occur in zirconia inlay where surface concavity was seen with explorer, whereas, in BioHPP PEEK inlays two cases (i.e., 10%) had more than 10% loss of existing anatomic form. This difference however was not found to be significant (P = 0.54), [Tables 3 and 4].

As for the marginal integrity, no change was seen at 1 week (baseline). However, at 3 months, 5% in BioHPP PEEK inlays and none in zirconia showed mild visible crevice indicating that the edge of restoration does not adapt closely to tooth structure (P = 0.31). At the end of

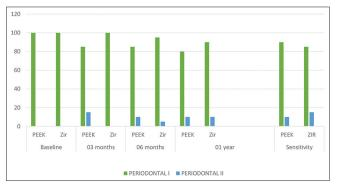

Figure 2: Comparison of periodontal status and sensitivity

6 months, 10% in Group A and 5% in Group B showed visible crack but the dentin was not exposed (P = 0.54). At the end of 1 year, in two cases with BioHPP PEEK inlays the probe extended into crevice and dentoenamel junction with moderate extent and 2 restorations were mildly exposed in both the groups (P = 0.37), [Tables 3 and 4].

Minor difference was seen between the periodontal status at baseline and at 01-year recall. At 03 months, three (15%) patients had mild inflammation in group A (P = 0.71). At 06 months, three (15%) patients in Group A and one patient in Group B had overt area of inflammation in the free gingival (P = 0.29). By the end of 1 year, two patients with mild and two patients with inflammation circumscribing the tooth with no break in epithelial attachment was seen in Group A and only two patients were seen with mild gingivitis in Group B (P = 0.37) [Tables 3 and 4]. The periodontal status between the two groups was not found to be significantly different at any of the time intervals (P = 0.71, 0.29, 0.37).

Similarly, when marginal discoloration was assessed, at 03 months only one case showed slight staining in the BioHPP PEEK group (P = 0.31). At 6-month interval, 10% in Group A and 5% in Group B showed mild stains (P = 0.54). By 01 year, three patients reported with slight staining and one with moderate discoloration at restoration tooth interface in Group A and two patients showed only mild staining in Group B (P = 0.37). The color match of all the inlays in both the groups was satisfactory and did not vary much from the baseline to the 01 year follow-up except for one inlay in both the groups (5%), [Tables 3 and 4].

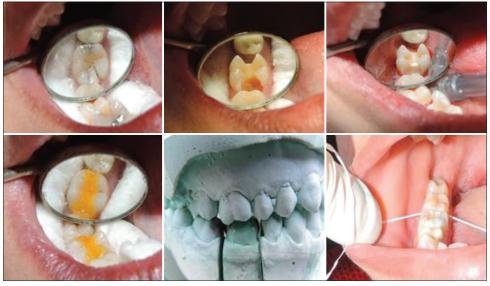

Figure 3: MOD class II inlay in Rt mandibular first molar (inlay type: BioHPP PEEK)

Rajamani, et al.: Comparative evaluation of CAD/CAM milled inlay restorations

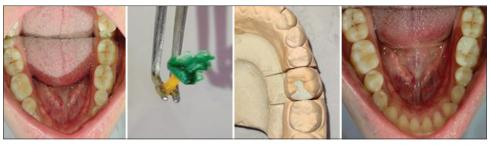

Figure 4: Class II inlay in Lt mandibular first molar (inlay type: Zirconia)

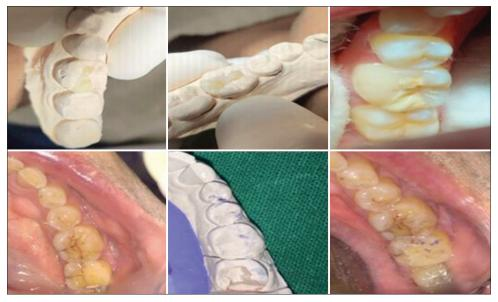

Figure 5: Class II inlay in Lt mandibular 1st molar (BioHPP PEEK) and Rt mandibular 2nd molar (zirconia)

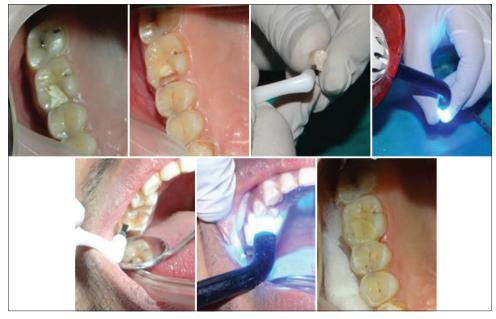

Figure 6: Class II inlay in Rt maxillary 1st molar (zirconia)

During the assessment of surface texture, one inlay each in both the groups showed rough gritty texture during 3-month, 6-month, and 1-year observation period. Thus,

the surface texture was comparable between the two groups and no significant difference was observed at any time interval. As for secondary caries, one inlay at 6 months

and two inlay at 1 year in the BioHPP PEEK group showed visual evidence of caries, whereas, in zirconia group, only one case showed secondary caries at the end of 1 year; however, these differences were not found to be significant (P = 0.31, P = 0.54).

While assessing the patient satisfaction, score 5 (excellent) was seen in around 50%–70% of the participants, 20%–40% scored it at 4 (good) and 10%–20% scored it at 3 (average) in BioHPP PEEK group. In zirconia inlay

group 50%–75% of the participants had given a score of 5 (excellent), 15%–40% scored it at 4 (good) and 5%–10% scored it at 3 (average). However, the percentage of participants with the various scores was not significant between the two groups (P > 0.05), [Tables 5 and 6].

While assessing sensitivity, 10% of the patient complained of sensitivity in BioHPP PEEK inlay restored teeth and 15% showed response to sensitivity in the zirconia inlay group and was statistically insignificant (P = 0.10), [Table 7].

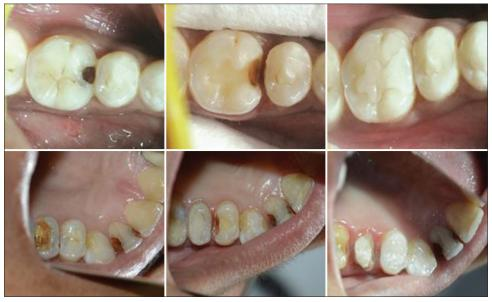

Figure 7: Class II inlays in Rt mandibular 1st molar (Zirconia) & Rt maxillary 1st premolar (BioHPP PEEK)

Table 3: Distribution of patients (percentage) according to the scores recorded at various time intervals for CAD/CAM milled BioHPP PEEK inlay (n=20)

	Anatomic contour									argin tegri		Р	eriod	ontal	statu	S		largina oloura		Colo	ur m	atch		urfac extur		Secor car	
	I	П	III	I	П	III	I	П	III	IV	V	I	П	III	-	Ш	III	I	Ш	Ш	T	II					
Baseline	100	-	-	100	-	-	100	-	_	-	-	100	-		100	-	-	100	-	_	100	-					
3 months	95	5	-	95	5	-	85	15	-	-	-	95	5	-	100	-	-	95	5	-	100	-					
6 months	95	5ª	-	90	10	-	85	10	5	-	-	90	10	-	100	-	-	95	5	-	95	5					
1 year	90	10 <sup>a</sup>	-	80 <sup>b</sup>	10	10	80	10	10°	-	-	80	15	5 <sup>d</sup>	95 <sup>e</sup>	5	-	95	5 <sup>f</sup>	-	90	10 <sup>g</sup>					

<sup>a</sup>At the end of 3 months only 1 case showed flattening and 2 cases by the end of 1 year, <sup>b</sup>Visible crevice was not seen in 16 cases by the end of 1 year, <sup>c</sup>Overt area of inflammation in the free gingiva with no break in epithelial attachment for 2 cases, <sup>d</sup>Marginal discoloration was increasing for 1 case every 03 months, <sup>c</sup>Colour match of all the inlays was satisfactory, <sup>f</sup>Surface texture was gritty only for 1 case, <sup>g</sup>Visual evidence of caries in only 2 cases. CAD/CAM: Computer aided design/computer aided manufacturing

Table 4: Distribution of patients (percentage) according to the scores recorded at various time intervals for CAD/CAM milled zirconia inlay (n=20)

	Anatomic contour													Periodontal status				Marginal discolouration			Colour match		Surface texture		Secondary caries	
	-	Ш	Ш	-	Ш	Ш	-	Ш	Ш	IV	V	-	П	Ш	-	П	Ш	-	Ш	Ш	1	II				
Baseline	100	-	-	100	-	-	100	-	-	-	-	100	-	-	100	-	-	100	-	-	100	-				
3 months	100	-	-	100	-	-	100	-	-	-	-	100	-	-	100	-	-	100	-	-	100	-				
6 months	95	5ª	-	95	5	-	95	5	-	-	-	95	5	-	100	-	-	95	5	-	100	-				
1 year	95	5ª	-	90	10 <sup>b</sup>	-	90	10°	-	-	-	90	10 <sup>d</sup>	-	95°	5	-	95	5 <sup>f</sup>	-	95	5 <sup>g</sup>				

<sup>a</sup>At the end of 6 months only 1 case showed flattening and 2 cases by the end of 1 year, <sup>b</sup>Visible crevice was seen in 2 cases by the end of 1 year, <sup>c</sup>Overt area of inflammation in the free gingiva with no break in epithelial attachment for 2 cases, <sup>d</sup>Marginal discoloration was slight in 2 cases, <sup>e</sup>Colour match of all the inlays was satisfactory, <sup>f</sup>Surface texture was gritty only for 1 case, <sup>g</sup>Visual evidence of caries in only 1 case. CAD/CAM: Computer aided design/computer aided manufacturing

Rajamani, et al.: Comparative evaluation of CAD/CAM milled inlay restorations

Table 5: Patient distribution (percentage) in various satisfaction scores for CAD/CAM milled BioHPP PEEK inlay and CAD/CAM milled zirconia inlay

			BioHPP inlay	'S	Zirconia inlays						
	Very bad	Bad	Average	Good	Excellent	Very bad	Bad	Average	Good	Excellent	
Chewing efficiency	0	0	20	30	50	0	0	10	40	50	
Colour match	0	0	10	20	70	0	0	10	30	60	
Contour	0	0	15	35	50	0	0	10	15	75	
Comfort	0	0	10	40	50	0	0	5	25	70	

Table 6: Comparison of patients (percentage) in both groups for evaluation scores

Characteristics	Averag	ge	P	Good		P	Excelle	P	
	BioHPP PEEK	Zirconia		BioHPP PEEK	Zirconia		BioHPP PEEK	Zirconia	
Chewing	20	10	0.88	30	40	0.51	50	50	-
Color	10	10	-	20	30	0.47	70	60	0.51
Contour	15	10	0.63	35	15	0.14	50	75	0.10
Comfort	10	5	0.55	40	25	0.31	50	70	0.20

Table 7: Comparison of sensitivity between the two groups

Sensitivity	Present	Absent	Р
Zirconia inlays	15	85	0.28
BioHPP inlays	10	90	

#### DISCUSSION

Ever-increasing demand for aesthetic restorations by patients and clinicians has led to the rapid development of newer esthetic dental materials. Increasingly CAD/CAM zirconia is becoming more accepted esthetic biomaterial including for inlay restorations. Numerous clinical studies have shown CAD/CAM restorations to be better than other indirect fabrication and zirconium oxide (ZrO2) has become a product of choice for inlay restorations; due to its superior physical properties and aesthetics and biocompatibility.<sup>[15,16]</sup> Posselt and Kerschbaum<sup>[17]</sup> in their study of 2,328 inlays and onlays placed in 794 patients found a Kaplan-Meier survival probability of 97.4% at 5 years and 95.5% at 9 years. A study by Berg and Dérand<sup>[18]</sup> found that over a period of 5 years, only 03 of the 115 CAD/CAM fabricated indirect restorations were fractured. In recent years, PAEK polymer-based materials like BioHPP PEEK have also gained clinical acceptance as a dental biomaterial. PEEK is a polymeric material, while zirconium oxide is ceramic. Therefore, their performance will be even more dissimilar than would be suggested by the difference in properties. Over the years PEEK has developed a high-density thermoplastic polymer based restorative material alternative, which has highly favourable physical and chemical properties, including hardness and toughness.<sup>[19]</sup> The fracture load of 3D printed PEEK inlays with milled ones, direct resin composite fillings, and sound teeth were compared in a study by Prechtel et al.[12] The authors found that indirect PEEK inlays showed a higher fracture load than the expected physiological and maximum chewing forces in the molar region. A literature search showed not many clinical studies have been carried out to compare these two biomaterials. This study was undertaken to compare and assess CAD/CAM zirconia and BioHPP PEEK as inlay restorative materials in posterior teeth.

Retention form is considered a vital factor for inlay restoration success and it is governed by numerous factors like geometry of preparation, size, type of cement used, and other factors. We found no loss retention in both the materials as per modified Ryge's criteria over a period of one year; there was 100% success of both materials on retention criteria.

The next factor assessed in the study was the anatomical contour [Tables 3 and 4]. It was found that 90% of the crowns had retained its anatomic contour in BioHPP PEEK and 95% had retained in zirconia Group at the end of 1 year. In our study, at the end of 1-year slight change in one case did occur in zirconia inlays where surface concavity was seen with explorer, whereas, these findings are similar to the results obtained by Crisp et al.[20] who assessed various all-ceramic crowns and observed no fracture or chipping off of the ceramic in their study. In BioHPP PEEK inlays, two cases had more than 10% loss of existing anatomic form. These changes in BioHPP PEEK inlays may be attributable to patient-dependent biting forces or occlusal prematurity which was not considered in the study. All the restorations showed satisfactory marginal integrity/ adaptation. Eighty-percent cases showed no changes in marginal integrity in BioHPP PEEK. 90% showed intact margins were observed in the zirconia group [Tables 3 and 4] at the end of 1 year, which may be attributed to dissolution of high viscosity luting cements.

The periodontal scores were found to be significantly different at the baseline and 1-year recall evaluation. By the end of 1 year 15% had moderate and mild inflammation in the BioHPP PEEK group whereas only 10% had mild symptoms in the zirconia group [Tables 3 and 4] [Figure 2]. This significant difference may be attributable to not adhering to standard oral hygiene protocol. Almost 95% of the color match for both the groups was found satisfactory and did not vary much from the baseline to the 1-year follow-up [Tables 3 and 4]. An all-ceramic restorations based study done by Costa-Palau *et al.*<sup>[21]</sup> found similar scores however, they suggested that this may be related to the operator's error in color matching.

In terms of marginal discoloration, zirconia inlays didn't show any changes in the first 3 months however mild discoloration was seen in 10% of cases at the end of 1 year. In Bio HPP PEEK inlays slight marginal discoloration was 15% of cases at the end of 1 year.

In our study, the surface texture of both the inlay groups showed the same results and were nonsignificant to each other [Tables 3 and 4]. Giordano<sup>[22]</sup> conducted an electron microscope-based study to compare production methods quality of traditionally and CAD/CAM fabricated ceramic restorations. The author found that CAD/CAM generated restorations did not exhibit any porosity when compared to powder-liquid mixed group and heat-pressed restorations. The author opined that this may be due to the homogeneity in the production stages of the CAD/CAM blocks.

Numerous studies have cited that secondary caries are the commonest reason for failure of dental restorations in general practice and it affects nearly 50% of all operative dentistry procedures delivered to adult patients. [23,24] Fasbinder *et al.* [24] based on their study opined that an increase in marginal gap size may result in degradation of the adhesive bond, which may lead to microleakage and subsequently secondary caries. In our study, secondary caries comparison also showed no significant differences amongst the two groups used in this study as 5% in zirconia inlays and 10% in BioHPP PEEK inlays were advocated at the end of 1 year follow-up.

Evaluation of patient satisfaction in this study found that about 50%–70% of the participants had given a score of 5 (excellent), 20%–40% of the participants gave a score of 4 (good) and around 10%–20% gave score of 3 (average) in BioHPP PEEK group whereas about 50%–75% of the participants had given a score of 5 (excellent), about 15%–40% gave a score of 4 (good) and about 5%–10% of the participants scored it at 3 (average) in respect to zirconia

inlays. All the parameters were statistically insignificant when compared with each other. In a previous study done on zirconia-based restoration by Peláez J *et al.*,<sup>[25]</sup> 72% of the participants gave a score of 1 (excellent) and 18% gave a score of 2 (good) for patient satisfaction.

In this study, 10% of the participants managed with BioHPP PEEK inlays complained of tooth sensitivity while, 15% of the participants in zirconia inlay group complained of tooth sensitivity. The results were statistically insignificant (P = 0.10), however, no clinical evidence was found to confirm the same.

# **CONCLUSION**

Within the limitations of this study, it can be concluded that alongwith excellent aesthetics, a high level of accuracy of fit (on parameters like retention, marginal quality and accuracy) can be achieved in inlay restorations with use of BioHPP PEEK materials. Although zirconia restorations are being extensively used for inlays, BioHPP PEEK can also be used as a suitable alternative. Considering the examination period of a year only, it was observed that BioHPP PEEK inlays showed promising clinical durability with good patient satisfaction and also matched zirconia inlays in terms of mechanical properties and biological reactions. As per the results of this study, it is recommended that BioHPP inlays can be used as suitable alternative to traditionally used zirconia in areas of esthetic demands. Further comparative studies over a longer observation period are required to strengthen the findings of this study.

# Financial support and sponsorship Nil.

# Conflicts of interest

There are no conflicts of interest.

# REFERENCES

- ADA Council on Scientific Affairs. Direct and indirect restorative materials. J Am Dent Assoc 2003;134:463-72.
- Shillingburg Herbert T Jr, Sather DA, Wilson EL Jr, Cain JR, Mitchell DL, Blanco LJ, et al. Fundamentals of Fixed Prosthodontics, Fourth Edition. 2012; Chicago: Quintessence Pub Co.
- Archibald JJ, Santos GC Jr, Moraes Coelho Santos MJ. Retrospective clinical evaluation of ceramic onlays placed by dental students. J Prosthet Dent 2018;119:743-48.e1.
- Blatz MB. Longterm clinical success of all ceramic posterior restorations. Quintessence Int 2002;33:415-26.
- Jensen ME, Redford DA, Williams BT, Gardner F. Posterior etchedporcelain restorations: An in vitro study. Compendium. 1987;8:615-7, 620-2
- Strub JR, Rekow ED, Witkowski S. Computer-aided design and fabrication of dental restorations: Current systems and future possibilities. J Am Dent Assoc 2006;137:1289-96.

- St Georges AJ, Sturdevant JR, Swift EJ Jr., Thompson JY. Fracture resistance of prepared teeth restored with bonded inlay restorations. J Prosthet Dent 2003;89:551-57.
- Homaei E, Farhangdoost K, Pow EH, Matinlinna JP, Akbari M, Tsoi JK. Fatigue resistance of monolithic CAD/CAM ceramic crowns on human premolars. Ceram Int 2016;42:15709-17.
- Piconi C and Maccauro G. Zirconia as a ceramic biomaterial. Biomaterials 1999;20:1-25.
- Sulaya K, Guttal SS. Clinical evaluation of performance of single unit polyetheretherketone crown restoration-a pilot study. J Indian Prosthodont Soc 2020;20:38-44.
- Hopp CD, Land MF. Considerations for ceramic inlays in posterior teeth: A review. Clin Cosmet Investig Dent. 2013;5:21-32.
- Prechtel A, Stawarczyk B, Hickel R. Fracture load of 3D printed PEEK inlays compared with milled ones, direct resin composite fillings, and sound teeth. Clin Oral Invest 2020;24:3457-66.
- Ryge G, Devincenzi RG. Assessment of the Clinical Quality of Health Care: Search for a Reliable Method. Evaluation & the Health Professions. 1983;6:311-26.
- Ryge G, Snyder M. Evaluating the clinical quality of restorations. J Am Dent Assoc 1973; 87:369-77.
- Zahn T, Zahn B, Janko S, Weigl P, Gerhardt-Szép S, Lauer HC. Long-term behaviour of double crown retained dentures with metal and metal-free secondary crowns and frameworks made of Vectri on all ceramic primary crowns: A prospective, randomized clinical trial up to 14 years. Clin Oral Investig 2016;20:1087-100.
- 16. Emera R. All-zirconia double crowns for retaining complete

- mandibular overdenture. Clinical and microbiological evaluation of natural abutments. Egypt Dent J 2016;62:1959-72.
- Posselt A, Kerschbaum T. Longevity of 2328 chairside Cerec inlays and onlays. Int J Comput Dent 2003;6:231-48.
- Berg NG, Dérand T. A 5-year evaluation of ceramic inlays (CEREC). Swed Dent J 1997;21:121-27.
- Vollmer R, Vollmer M, Anger M, Valentin R. Double crowns made of a new high performance polymer. Implants 2014;3:24-30.
- Crisp RJ, Cowan AJ, Lamb J, Thompson O, Tulloch N, Burke FJ. A clinical evaluation of all-ceramic bridges placed in UK general dental practices: First-year results. Br Dent J 2008;205:477-82.
- Costa-Palau S, Torrents-Nicolas J, Brufau-de Barbera M, Cabratosa-Termes J. Use of polyetheretherketone in the PEEK material in dentistry Tekin et al. 92 IDR — Volume 8, Number 2, 2018 fabrication of a maxillary obturator prosthesis: a clinical report. J Prosthet Dent. 2014;112:680-82.
- Giordano R. Materials for chairside CAD/CAM-produced restorations. J Am Dent Assoc 2006;137:14-21.
- Mjör IA, Toffenetti F. Secondary caries: A literature review with case reports. Quintessence Int. 2000;31:165-79.
- 24. Fasbinder DJ, Dennison JB, Heys DR, Lampe K. The clinical performance of CAD/CAM-generated composite inlays. J Am Dent Assoc 2005;136:1714-23.
- Peláez J, Cogolludo PG, Serrano B, Lozano JF, Suárez MJ. A prospective evaluation of zirconia posterior fixed dental prostheses: Three-year clinical results. J Prosthet Dent 2012;107:373-79.

# **Author Help: Reference checking facility**

The manuscript system (www.journalonweb.com) allows the authors to check and verify the accuracy and style of references. The tool checks the references with PubMed as per a predefined style. Authors are encouraged to use this facility, before submitting articles to the journal.

- The style as well as bibliographic elements should be 100% accurate, to help get the references verified from the system. Even a single spelling error or addition of issue number/month of publication will lead to an error when verifying the reference.
- Example of a correct style
   Sheahan P, O'leary G, Lee G, Fitzgibbon J. Cystic cervical metastases: Incidence and diagnosis using fine needle aspiration biopsy.
   Otolaryngol Head Neck Surg 2002;127:294-8.
- Only the references from journals indexed in PubMed will be checked.
- Enter each reference in new line, without a serial number.
- Add up to a maximum of 15 references at a time.

248

- If the reference is correct for its bibliographic elements and punctuations, it will be shown as CORRECT and a link to the correct article in PubMed will be given.
- If any of the bibliographic elements are missing, incorrect or extra (such as issue number), it will be shown as INCORRECT and link to
  possible articles in PubMed will be given.